
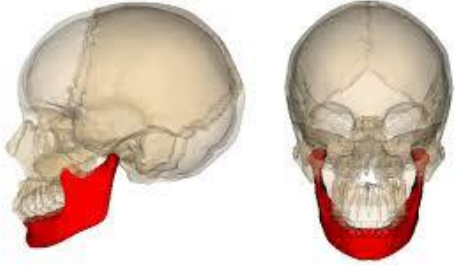

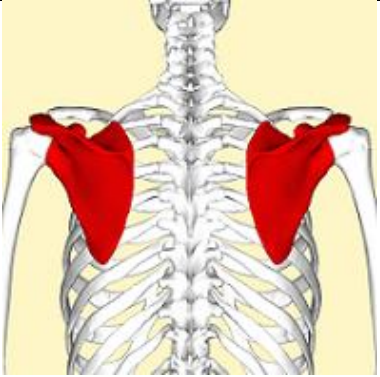
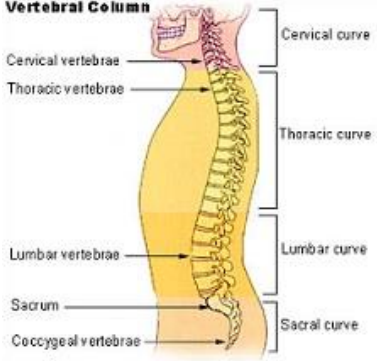

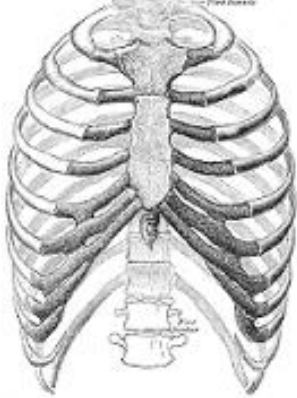

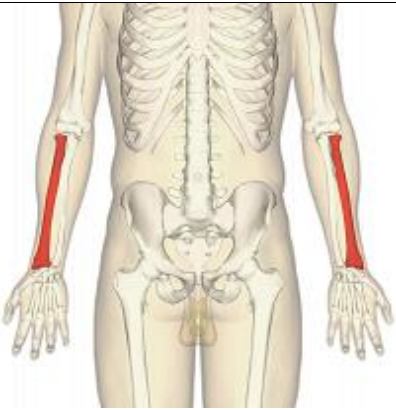
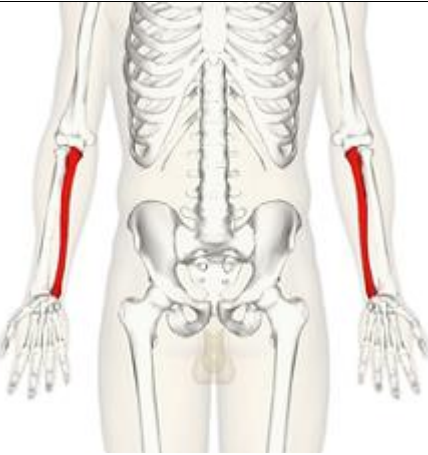








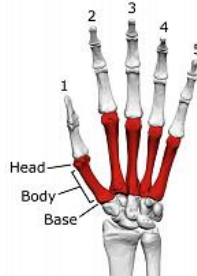
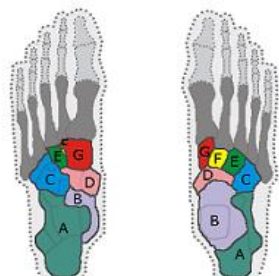
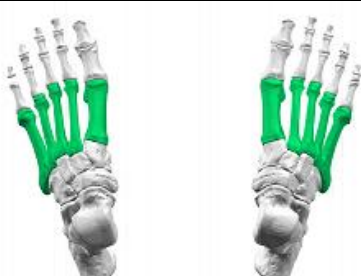
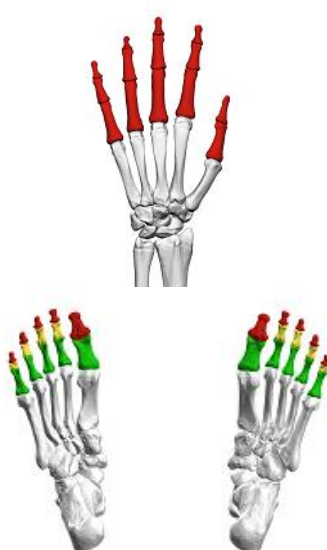
**Triple-Entry Bones Vocabulary Worksheet Answer Key**

<b>Word</b> ...and where you have heard it before...	<b>Definition</b> In your own words!	<b>Memory aid or sketch</b>
<p><b>cranium</b></p>	<p>The part of the skull that encloses the brain.</p>	 <p>Image source: <a href="http://pixabay.com/en/skull-cracked-head-skeleton-side-31060/">http://pixabay.com/en/skull-cracked-head-skeleton-side-31060/</a></p>
<p><b>mandible</b></p>	<p>The lower part of the jaw</p>	 <p>Image source: <a href="http://commons.wikimedia.org/wiki/File:Mandible_bone.png">http://commons.wikimedia.org/wiki/File:Mandible_bone.png</a></p>
<p><b>clavicle</b></p>	<p>The collarbone; between scapula and sternum; makes up part of the shoulder</p>	 <p>Image source: <a href="http://en.wikipedia.org/wiki/Clavicle">http://en.wikipedia.org/wiki/Clavicle</a></p>
<p><b>scapula</b></p>	<p>The shoulder blade; connects the humerus (upper arm bone) with the clavicle (collarbone)</p>	 <p>Image source: <a href="http://en.wikipedia.org/wiki/Scapula">http://en.wikipedia.org/wiki/Scapula</a></p>

<p><b>vertebral column</b></p>	<p>The backbone or spine</p>	 <p>Image source: <a href="http://en.wikipedia.org/wiki/Vertebral_column">http://en.wikipedia.org/wiki/Vertebral_column</a></p>
<p><b>sternum</b></p>	<p>The breast plate; along with the ribs, forms the protective rib cage</p>	 <p>Image source: <a href="http://en.wikipedia.org/wiki/Sternum">http://en.wikipedia.org/wiki/Sternum</a></p>
<p><b>ribs</b></p>	<p>A series of curved bones that are articulated with the vertebrae, and occur in pairs</p>	 <p>Image Source: <a href="http://en.wikipedia.org/wiki/Rib">http://en.wikipedia.org/wiki/Rib</a></p>
<p><b>humerus</b></p>	<p>The long bone in the upper arm, connecting the shoulder and the elbow</p>	 <p>Image source: <a href="http://en.wikipedia.org/wiki/Humerus">http://en.wikipedia.org/wiki/Humerus</a></p>

<p><b>radius</b></p>	<p>The smaller, shorter long bone in the lower arm, between the elbow and the thumb-side of the wrist</p>	 <p>Image source: <a href="http://en.wikipedia.org/wiki/Radius_(bone)">http://en.wikipedia.org/wiki/Radius_(bone)</a></p>
<p><b>ulna</b></p>	<p>The larger, longer long bone in the lower arm, on the side of the pinky finger</p>	 <p>Image source: <a href="http://en.wikipedia.org/wiki/Ulna">http://en.wikipedia.org/wiki/Ulna</a></p>
<p><b>pelvic girdle</b></p>	<p>Lower hip bones</p>	 <p>Image source: <a href="http://en.wikipedia.org/wiki/Human_pelvis">http://en.wikipedia.org/wiki/Human_pelvis</a></p>
<p><b>femur</b></p>	<p>Strongest and longest bone in the body, upper leg bone</p>	 <p>Image source: <a href="http://en.wikipedia.org/wiki/Femur">http://en.wikipedia.org/wiki/Femur</a></p>

<p><b>patella</b></p>	<p>The kneecap; flat triangular bone at front of knee joint</p>	 <p>Image source: <a href="http://www.medicalgraphics.de/en/free-pictures/skeleton/knee-bones-front.html">http://www.medicalgraphics.de/en/free-pictures/skeleton/knee-bones-front.html</a></p>
<p><b>fibula</b></p>	<p>The outer, thinner lower bone in the leg</p>	 <p>Image source: <a href="http://en.wikipedia.org/wiki/Fibula">http://en.wikipedia.org/wiki/Fibula</a></p>
<p><b>tibia</b></p>	<p>The larger and stronger bone below the knee in the leg</p>	 <p>Image source: <a href="http://en.wikipedia.org/wiki/Tibia">http://en.wikipedia.org/wiki/Tibia</a></p>
<p><b>carpus (carpal bones)</b></p>	<p>Cluster of eight bones making up the wrist</p>	 <p>Image source: <a href="http://en.wikipedia.org/wiki/Carpus">http://en.wikipedia.org/wiki/Carpus</a></p>

<p><b>metacarpus (metacarpal bones)</b></p>	<p>Five long bones, connecting each finger to the wrist</p>	 <p>Image source: <a href="http://en.wikipedia.org/wiki/Metacarpus">http://en.wikipedia.org/wiki/Metacarpus</a></p>
<p><b>tarsus (tarsal bones)</b></p>	<p>Cluster of seven bones, making up the ankle, heel, and arch of the foot</p>	 <p>Image source: <a href="http://en.wikipedia.org/wiki/Tarsus_(skeleton)">http://en.wikipedia.org/wiki/Tarsus_(skeleton)</a></p>
<p><b>metatarsus (metatarsal bones)</b></p>	<p>Five long bones, connecting each of the toes to the ankle</p>	 <p>Image source: <a href="http://en.wikipedia.org/wiki/Metatarsus">http://en.wikipedia.org/wiki/Metatarsus</a></p>
<p><b>phalanges</b></p>	<p>The fingers and toes</p>	 <p>Image sources: <a href="http://commons.wikimedia.org/wiki/File:Phalanges_of_the_hand_(left_hand)_02_dorsal_view.png">http://commons.wikimedia.org/wiki/File:Phalanges_of_the_hand_(left_hand)_02_dorsal_view.png</a> and <a href="http://commons.wikimedia.org/wiki/File:Phalanges_of_the_foot05_inferior_view.png">http://commons.wikimedia.org/wiki/File:Phalanges_of_the_foot05_inferior_view.png</a></p>